Elaborato da Dott.ssa Sara Zullino

SOD Medicina Prenatale - DAIMI  
Azienda Ospedaliera Universitaria Careggi, Firenze

*Thanks to Dott.ssa Lucia Pasquini and Dott.ssa Chiara Franchi*

G1 11+2 settimane. Anamnesi familiare, patologica prossima e remota e farmacologica negative



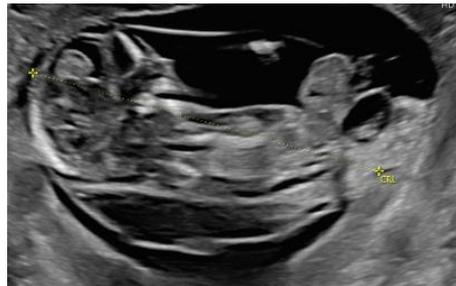

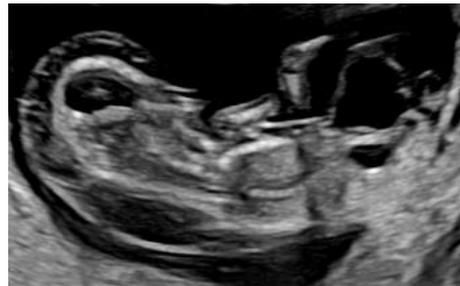

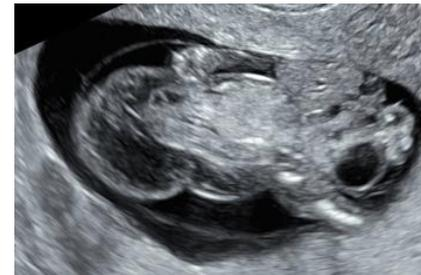

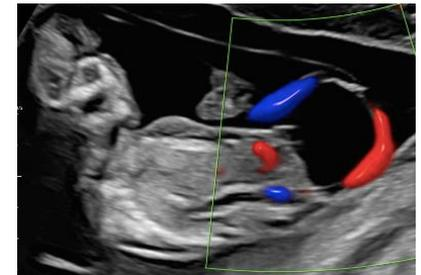

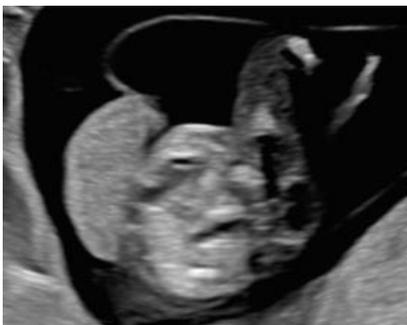

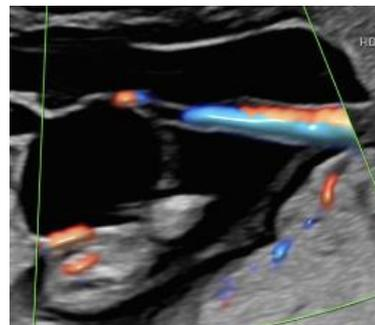

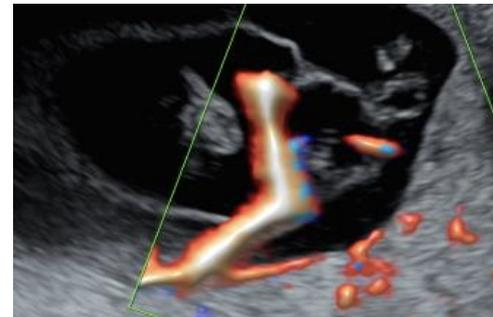

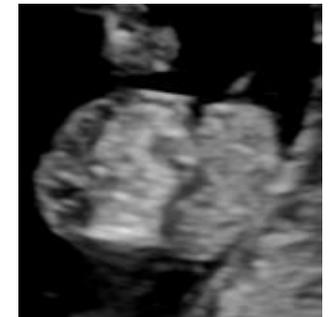

## Di cosa si tratta?

1. Estrofia vescicale
2. Body stalk anomaly
3. Grande onfalocele
4. Idrope fetale